

Vulval Aggressive Angiomyxoma – A Rare Entity

Prof. Jayakar Thomas

Emeritus Professor, The Tamil Nadu Dr. MGR Medical University, Chennai

Abstract

Aggressive Angiomyxoma is a very rare, distinctive, locally invasive soft tissue tumor that occurs most commonly in the perineum, pelvis, vulva, and vagina. It is seen mostly in women of the reproductive age group. It has a tendency for recurrence locally, the treatment being surgical excision. We hereby describe a case of a 38-year-old patient with a pedunculated growth on the right labium majora.

Keywords: Angiomyxoma, Pedunculated, Vulva

Introduction

Aggressive Angiomyxoma is an uncommon, slowly growing myxoid, mesenchymal neoplasm. It is known to most frequently occur in the pelvic, perineal, and vulvovaginal regions. It has a high recurrence but a very low tendency to metastasize. Steeper and Rosai first reported it in 1983¹. It usually presents as a polyp or pedunculated growth of the vulva and is diagnosed on Histopathological examination. Estrogen and progesterone receptors are commonly found in Angiomyxomas². It is, therefore, most likely to grow during pregnancy and hormonal therapy. Surgical excision is the most preferred treatment, whereas other modalities may also be needed.

Case Report

A 38-year-old female patient presented to our Skin OPD with a swelling in the genitalia in the last three years. It was slowly growing throughout and increased in size from the previous six months. There was no history of pain, discharge from the lesion, vulval discharge, bleeding, ulceration, sexual difficulty, constitutional symptoms, except for

a feeling of something hanging while standing and walking. She had regular menstrual cycles.

Local examination showed a well-circumscribed pedunculated polypoidal fleshy mass measuring 4 x 5 cm, with a thickened stalk of 8cm. On palpation, it was non-tender with a soft and spongy consistency. The tumor was lobulated and had few well-defined depigmented patches and macules. Inguinal lymph nodes were not enlarged. Vagina and rest of vulva were normal. [Figure 1]



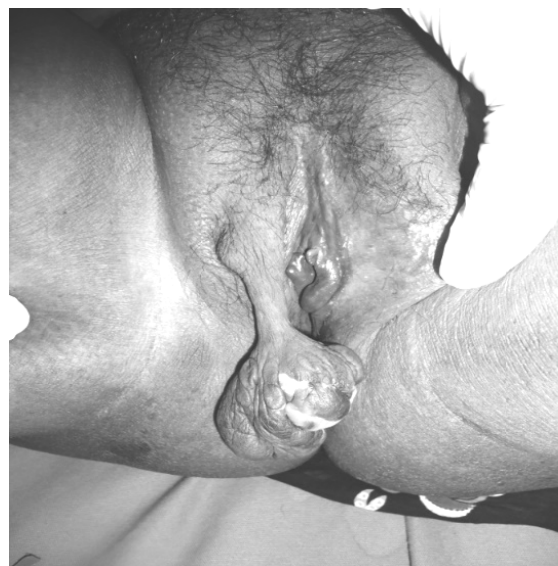

Figure 1: A well-defined pedunculated growth measuring 4x5cm, with the stalk measuring 8cm seen arising from right labium majora

The tumor was surgically removed and sent for histopathological examination. On Histopathology, epidermal atrophy was seen. Dermis showed numerous thick-walled blood vessels in the background of myxoid stroma admixed with stellate and spindle-shaped fibroblasts. Based on these features, we came to a diagnosis of Aggressive Angiomyxoma. [Figure 2, 3, 4, and 5]

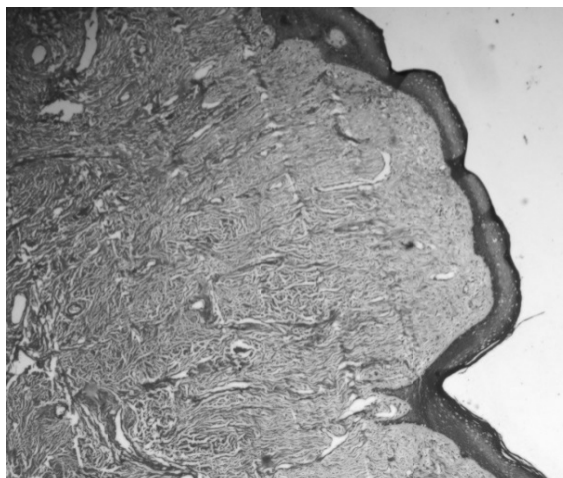

Figure 2: Histopathology in Scanner view shows epidermal atrophy, multiple blood vessels in the myxoid stroma, H&E staining

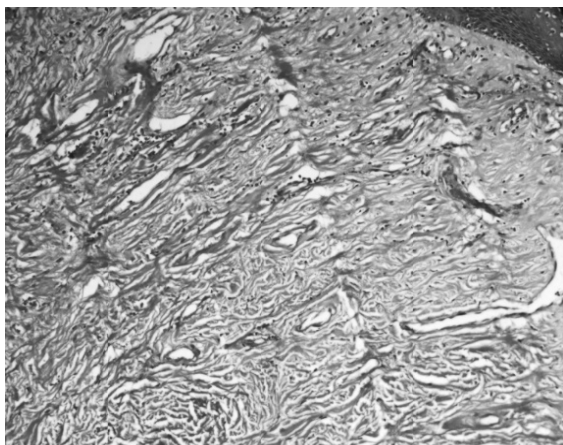

Figure 3: Low power view showing numerous thick-walled blood vessels in the dermis, H&E staining



Figure 4: Higher magnification showing stellate and spindle-shaped fibroblasts, H&E staining

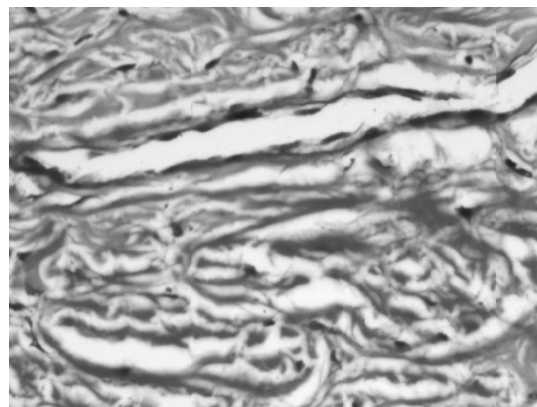

Figure 5: Histopathology showing thick lining of the blood vessels, H&E staining

Discussion

Aggressive Angiomyxoma presents as an asymptomatic mass in the genital region of women in the reproductive age group, occasionally reported in males (M:F = 1:6)². It is usually termed as “aggressive,” which denotes its tendency to be locally invasive and for its recurrence after removal. Common sites of occurrence include the vulva, vagina, perineum, pelvis, and urinary bladder.

Angiomyxomas are classified as Superficial or Cutaneous myxomas and Aggressive Angiomyxomas. Superficial angiomyxomas present in middle-aged adults as a single polypoidal lesion in the head and neck region, and maybe confused with Acrochordon or Neurofibroma; on the other hand, Aggressive Angiomyxomas are seen mostly in women of reproductive age, distributed in the pelvic-perineal regions².

Aggressive Angiomyxomas are hormonally responsive neoplasms believed to be arising from specialized mesenchymal cells or multipotent perivascular progenitor cells in the pelvic-perineal region, which have variable myofibroblastic features or can be even due to translocation of chromosomal 12³.

Aggressive Angiomyxoma in the vulva maybe misdiagnosed as Lipofibroma, Bartholin cyst, and Labial cyst. Angiomyofibroblastoma, Fibroepithelial stromal polyps, Myxoid

leiomyomas, Myxoid lipomas, Cellular angiofibroma, and Smooth muscle tumors should also be taken into consideration in the differential diagnosis for a polypoidal mass arising in the perineum³.

Aggressive Angiomyxoma very rarely metastasizes, with a few cases of multiple metastasis⁴ being reported in the literature. One case of Vulval Aggressive Angiomyxoma associated with Systemic Lupus Erythematosus has been reported⁵.

Aggressive Angiomyxoma is a myxoid tumor with a prominent thick and thin-walled vascular component. Spindle and stellate-shaped cells maybe seen in a myxoid background with prominent vasculature and no cellular atypia. Immunohistochemical staining is positive for Actin, Desmin, Vimentin, ER, PR and negative for S100 and CEA⁶.

Complete excision of the lesion is done whenever possible, avoiding mutilating surgery, adjunct therapy using arterial embolization, and or hormonal treatment maybe required in cases of partial resection of the tumor. Radiotherapy and Chemotherapy are also a part of adjunctive therapy. An alternative treatment modality is Gonadotropin-releasing hormone agonists, which have shown success in a few case reports^{7,8}. Periodic follow-up maybe required upto 15 years after excision, for which MRI can be used to detect recurrences⁹.

Conclusion

Aggressive Angiomyxoma, though a rare entity, should be considered when an insidiously growing painless mass is seen in the vulvovaginal area, especially in premenopausal women in the 3rd to 4th decade. A high level of suspicion is required to make a clinical diagnosis. It is diagnosed mostly based on Histological features. Once optimally treated

with surgical excision, less rates of recurrence can be expected. This case of aggressive vulval Angiomyxoma is reported due to its rarity of occurrence.

References

1. Steeper TA, Rosai J. Aggressive angiomyxoma of the female pelvis and perineum. Report of nine cases of a distinctive type of gynecologic soft-tissue neoplasm. *The American journal of surgical pathology*. 1983 Jul;7(5):463-75.
2. Han-Geurts IJ, van Geel AN, van Doorn L, M den Bakker, Eggermont AM, Verhoef C. Aggressive angiomyxoma: Multimodality treatments can avoid mutilating surgery. *Eur J Surg Oncol* 2006; 32:1217-21.
3. Alameda F, Munné A, Baró T, Iglesias M, Condom E, Lloreta-Trull J, Serrano S. Vulvar angiomyxoma, aggressive Angiomyxoma, and angiofibroma: an immunohistochemical and ultrastructural study. *Ultrastructural pathology*. 2006 Jan 1;30(3):193-205.
4. Siassi RM, Papadopoulos T, Matzel KE. Metastasizing aggressive Angiomyxoma. *New England Journal of Medicine*. 1999 Dec 2;341(23):1772.
5. Pahwa P, Khaitan BK, Rao A, Kriplani A, Mahey R, Subbarao KC. Aggressive Angiomyxoma of the vulva in a patient with systemic lupus erythematosus. *Indian Journal of Dermatology, Venereology, and Leprology*. 2012 May 1;78(3):361.
6. Barut A, Harma M, Harma M, Ozardali I. Giant pedunculated aggressive Angiomyxoma of the vulva: report of a case. *J Turkish-German Gynecol Assoc*. 2009 Mar 1;10:52-4.
7. Calonje E, Fletcher CD. Aneurysmal benign fibrous histiocytoma: clinicopathological analysis of 40 cases of a tumour frequently misdiagnosed as a vascular neoplasm. *Histopathology*. 1995 Apr;26(4):323-31.
8. Folpe AL, Fanburgh-Smith JC, Miettinen M, et al. Atypical glomus tumors: analysis of 52 cases, with a proposal for the reclassification of glomus tumors. *Am J Surg Pathol* 2001 ; 25 : 1 – 12.
9. Fine BA, Munoz AK, Litz CE, Gershenson DM. Primary medical management of recurrent aggressive Angiomyxoma of the vulva with a gonadotropin-releasing hormone agonist. *Gynecologic oncology*. 2001 Apr 1;81(1):120-2.